

Effects of Intratympanic Steroid on Cisplatin Ototoxicity: An Electrophysiological and Ultrastructural Study

Abdullah TAS¹, Erdogan BULUT^{2,3}, Memduha TAS², Recep YAGIZ¹, Pınar TURAN⁴, Aydın HUSEYİNOĞLU⁵, Ahmet R. KARASALİHOĞLU¹

¹ Trakya University Faculty of Medicine, Department of Otorhinolaryngology, Edirne

² Trakya University Faculty of Health Sciences, Department of Audiology, Edirne

³ Trakya University Faculty of Medicine, Department of Physiology Edirne

⁴ Marmara University Faculty of Medicine, Department of Histology and Embryology, Istanbul.

⁵ Ağrı State Hospital, Department of Otorhinolaryngology, Ağrı, TURKEY

ABSTRACT

Ototoxicity refers to the inner ear dysfunction caused by a drug or a chemical agent which manifests as hearing loss or balance impairment, or both. Currently, antibiotics, diuretics, anti-inflammatory drugs, antineoplastic agents, antimalarial drugs and some other agents are known to cause ototoxicity. Cisplatin is an antineoplastic agent for which the ototoxicity incidence may vary based on the treatment protocol. In the present study, we aimed to perform an electrophysiological and ultrastructural evaluation regarding the protective effectiveness of intratympanic steroids on cisplatin ototoxicity. Electrophysiological assessment included tympanometry and auditory brainstem response (ABR), and 16 guinea pigs (32 ears) with normal hearing were randomly assigned to 4 groups as follows: control, cisplatin, cisplatin/steroid and cisplatin/physiological saline. Following the electrophysiological measurements, temporal bones were dissected for ultrastructural examinations. In the cisplatin group, a statistically significant ($p < 0.05$) threshold difference was noted for the ABR test versus the other groups while this threshold difference was lower in the cisplatin/steroid group compared to the other groups. Ultrastructural evaluations revealed abnormal outer hair cell stereocilia morphology and severe degenerative changes in the cisplatin and cisplatin/physiological saline groups. Mild degenerative alterations were seen in the outer hair cell stereocilia morphology in the guinea pig cochlea administered with intratympanic steroid. We believe intratympanic steroid administration showed protective effectiveness on the cisplatin-induced ototoxic damage in our study.

Keywords: Cisplatin, Electron microscopy, Auditory evoked brainstem responses, Methylprednisolone

ÖZET

Cisplatin Ototoksitesinde İntratimpanik Steroid Etkinliği: Elektrofizyolojik ve Ultrastruktürel bir Çalışma

Ototoksitesite, bir ilacın ya da kimyasal ajanın, işitme kaybı, denge bozukluğu ya da her iki semptomu birden ortaya çıkaracak şekilde iç kulak disfonksiyonuna neden olmasıdır. Günümüzde antibiyotikler, diüretikler, antiinflamatuarlar, antineoplastik ajanlar, antimalarial ilaçlar ve diğer bazı ilaçların ototoksitesiteye neden olduğu bilinmektedir. Cisplatinin tedavi protokollerine bağlı olarak ototoksitesite insidansı değişiklik gösteren antineoplastik bir ajandır. Bu amaçla çalışmamızda, cisplatin ototoksitesitesi üzerinde intratimpanik steroid uygulamaların koruyucu etkinliğini elektrofizyolojik ve ultrastruktürel olarak değerlendirdik. Elektrofizyolojik değerlendirmeye timpanometri ve işitsel beyinsapı yanıtları (ABR) dahil edildi ve işitmesi normal olarak değerlendirilen 16 kobay (32 kulak) kontrol, cisplatin, cisplatin/steroid ve cisplatin/serum fizyolojik grupları olmak üzere rastgele olarak 4 gruba ayrıldı. Elektrofizyolojik ölçümler sonrası ultrastruktürel incelemeler için temporal kemikler disseke edildi. Cisplatin grubunda, diğer gruplara göre ABR testinde istatistiksel olarak anlamlı derecede eşik farklılığı ($p < 0.05$) bulunur iken bu eşik farklılığı cisplatin/steroid grubunda diğer gruplara göre daha düşük elde edildi. Ultrastruktürel değerlendirmelerde ise cisplatin ve cisplatin/serum fizyolojik gruplarında anormal dış tüylü hücre stereosilya morfolojisi ve ağır dejeneratif değişiklikler gözlemlendi. İntratimpanik steroid uygulama yapılan kobay koklearında ise dış tüylü hücre stereosilya morfolojisinde hafif derecede dejeneratif değişiklikler gözlemlendi. Çalışmamızda cisplatinine bağlı ototoksik hasarda intratimpanik steroid uygulamaların koruyucu etkinliği olduğunu düşünmekteyiz.

Anahtar Kelimeler: Cisplatin, Elektron mikroskobu, İşitsel uyarılı beyinsapı yanıtları, Metilprednizolon

INTRODUCTION

Ototoxicity is a common term for the defects seen in cochlear and vestibular organs following the interaction with various therapeutic agents and chemicals.¹⁻³ The criterion to determine that a culprit medicine is actually ototoxic is as follows: if a substance has bilaterally caused at least a 10dB loss between the frequencies of 250 and 8000, this substance is deemed ototoxic; however, these frequencies may be higher at first involvements with agents such as aminoglycoside and cisplatin.³ Cis-dichlorodiammineplatinum II, known as cisplatin, is a potent antineoplastic agent used for the treatment of various malignant tumours such as ovarian, testicular, bladder, liver, head and neck cancers.⁴ Cisplatin is a broad-spectrum, platinum-derived organic chemotherapeutic agent which is not period-specific. Chloride and ammonium are present in cis position at the central domain of the platinum atom.^{5,6} Only the cis isomer is cytotoxic.⁶ Cisplatin exerts its therapeutic effect by forming cross-links between DNA double strands as well as inter-strand links. This leads to inhibition of DNA synthesis and transcription, and the cell cannot divide. Binding to DNA and cytoplasmic proteins may result in cytotoxic effects. This effect is considerably important for cellular toxicity.^{4,6,7} Cisplatin ototoxicity manifests as tinnitus, dizziness and hearing loss in clinical practice. This hearing loss is a permanent, progressive and a sensory-neural type hearing loss that moves through lower frequencies over time while it involves only high frequencies initially.⁸ Primary target cells of cisplatin ototoxicity are the outer hair cells (OHCs), which are more marked in basal turns of cochlea.⁷ Corticosteroids are among the most commonly used medicines due to their anti-inflammatory, anti-allergic and immunosuppressive effects.^{9,10} The inhibition of inflammation by autoimmune dysfunction through the immune or direct effects of steroids on inner ear neuroepithelium may be the expected benefits of using corticosteroids in inner ear disorders.^{11,12} Glucocorticoids (dexamethasone, prednisone, methylprednisolone etc.) constitute a potential drug class with protective effectiveness against ototoxicity. Furthermore, systemic glucocorticoids are used for the treatment of hearing loss when the aetiology is unknown in cochlear

conditions such as idiopathic hearing loss, tinnitus, Meniere's Disease, endolymphatic hydrops and autoimmune inner ear disorders.¹¹⁻¹³ Corticosteroids have been shown to limit reactive oxygen species in the inner ear.¹⁴ Experimental studies have demonstrated protective effects of corticosteroids in aminoglycoside-induced ototoxicity, which is thought to have a similar pathogenesis to that of cisplatin-induced ototoxicity^{15,16}, and the presence of corticosteroid receptors in inner ear structures suggests that steroids may have various effects in the inner ear.¹⁷ Proposed mechanisms of action include the notion that steroids administered to the middle ear vestibule move through the round window, improve cellular oedema and metabolic disorders, provide membrane stabilisation and suppress irritating or hypersensitive conditions of the inner ear sensory cells with sedative effects.^{11,12} The movement of the medicine injected into tympanic cavity towards inner ear through the round window makes this area a target for administering inner ear treatment.^{11,13} Intratympanic administration is a term used to define the process where a liquid medicine, mainly aminoglycosides and steroids, is given into the middle ear from the tympanic membrane, where the medicine is transferred into the inner ear through diffusion with the direct interaction of the round window membrane.^{11,13,15}

Therefore, the aim of the present study is the electrophysiological and ultrastructural investigation of intratympanic steroid activity in guinea pigs with experimentally induced cisplatin ototoxicity.

MATERIALS AND METHODS

Animals

This study was approved by the Animal Experiments Local Ethics Committee (protocol number 2007/079), Trakya University, Turkey. Sixteen healthy young-adult (age, 4-6 months) pigmented guinea pigs (weight, 600-900 g; gender, male) with normal auro-palpebral reflex were included in the study. All animals underwent bilateral otoscopic examination and audiologic evaluation including 1000Hz probe-tone tympanometry and auditory brainstem response (ABR) test. Baseline ABR measurement was performed 1 day before the experiment and 3 days after a single dose of cispl-

atin administration.¹⁸⁻²⁰ Animals were placed in a sound-isolated chamber. All measurements were performed under general anaesthesia. Guinea pigs were anaesthetised with IM injection of Ketamine (40 mg/kg; Ketalar ampoule, Pfizer, Istanbul) and Xylazine (10 mg/kg; Rhompun vial, Bayer, Istanbul). Body temperature was maintained at 38°C with a warming blanket. Our study was performed in two stages: the electrophysiological stage, and the ultrastructural stage.

Drug Administration

In intratympanic injections²¹, methylprednisolone (250 mg/4mL, prednol-L, Mustafa Nevzat, Istanbul, Turkey) and physiological saline (0.9% NaCl; Eczacıbasi, Istanbul, Turkey) were administered to the postero-inferior quadrant of tympanic membrane with a volume of ~0.1-0.2 mL (until the middle ear was filled). In intraperitoneal injections^{18,20}, a single dose of cisplatin (Cisplatin Ebewe, Liba, Istanbul, Turkey) 16 mg/kg/day was applied to the guinea pigs.

Electrophysiological Examination

Tympanometric recordings

Probe tone was set at 1000 Hz. The pump speed was 100 daPa/sec. The pressure range of measurement was set to +200 daPa and -200 daPa. Type "A" tympanograms (peak pressure was between +100 daPa and -100 daPa) were accepted as normal.

ABR Recordings

The ABR responses were recorded by three silver needle electrodes, placed subdermally over the vertex (positive), the ipsilateral mastoid (negative) and the contralateral mastoid (ground/reference) of the guinea pig. Click stimuli were delivered through an E-A-R Tone 3A (Aearo Co, Indianapolis) insert earphone, and ABR was recorded by using BRA2-05/95 version 5.XX Danplex, Germany. The repetition rate was 10/sec, and an average of 300 sweeps were recorded. The stimulus intensity was initially 80 dB nHL, followed by 10-dB

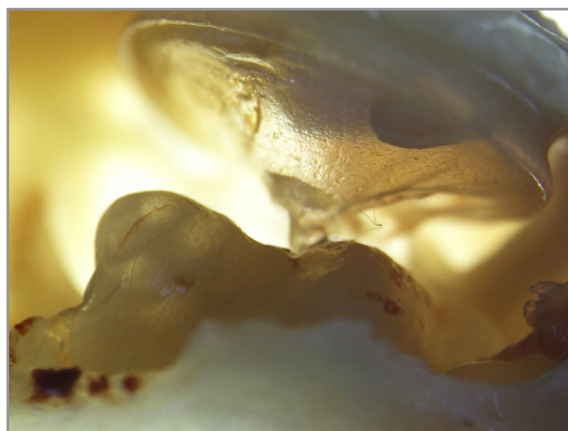

Figure 1. Following the dissection of temporal bone, otic capsule and cochlea were exposed (Magnification ratios: 15 X 1.5 X 11.2).

decrements until waveforms were no longer present, thus determining the threshold of ABR. The ABR threshold was defined as the lowest dB nHL level that produced a reliable peak III in the ABR waveforms. ABR recordings were repeated 3 days after the last dose of cisplatin in order to record the threshold shifts.

Ultrastructural Examination

After decapitation, temporal bones were stored with 2.5% glutaraldehyde in 0.1 M phosphate buffer for 12 hours, and subsequently rinsed with 0.1 mL/L phosphate buffer at pH 7.4 for 1 day. After incubation in 0.1 M Na-EDTA (Sigma-Germany) decalcifier (pH 7.4) for three weeks, tympanic bullae of temporal bones were opened, and the otic capsule of cochlea was removed (Figure 1) under stereo-microscopy (Olympus 1x71 S8 F3, Japan). Post-fixation of cochleas was performed with 1% osmium tetroxide in phosphate buffer for 1 hour, and then rinsed with phosphate buffer. The tissues were dehydrated through a graded series of ethanol. Tissues were then critical-point dried with amylacetate in a critical-point drier (CPD 010, Balzer Union, Liechtenstein) and sputter-coated with gold palladium in a Bio-Rad-SC502 (Hemel Hempstead, Herts, UK) sputter coater. The surface of the organ of Corti was examined and photographed with a scanning electron microscope (JEOL 6510LV, Tokyo, Japan).

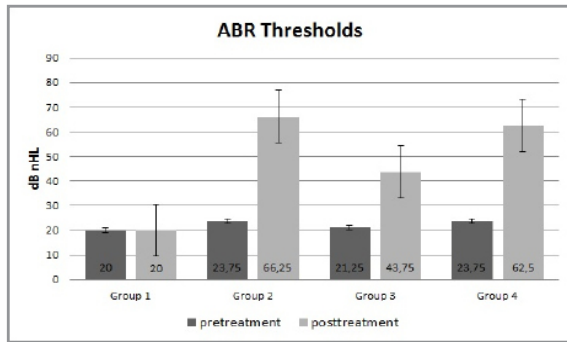

Figure 2. Thresholds of ABR in all groups

Study Protocol

Sixteen (n= 32 ears) guinea pigs with normal bilateral hearing were included. Guinea pigs were randomly divided into four groups and treated as follows:

Group 1 (Control group, n= 8 ears): No interference or drug administration was applied to the guinea pigs in this group. Group 2 (Cisplatin group, n= 8 ears): Intraperitoneal single-dose cisplatin 16 mg/kg/day was administered to the guinea pigs in this group. Group 3 (Cisplatin/steroid group, n= 8 ears): Intraperitoneal single-dose cisplatin 16 mg/kg/day and intratympanic methylprednisolone 6.25 mg (250 mg/4mL) were administered to the guinea pigs in this group. Group 4 (Cisplatin/physiological saline group, n= 8 ears): Intraperitoneal single-dose cisplatin 16 mg/kg/day and intratympanic physiological saline (0.9% NaCl) were administered to the guinea pigs in this group. After the completion of electrophysiological measurements, guinea pigs were sacrificed to remove the cochleas for ultrastructural examination. The surface topography of the organ of Corti was examined and photographed with a scanning electron microscope (SEM). Relevant changes (site of degeneration) were evaluated^{22,23} as normal OHCs with intact V or W-shaped stereocilia bundles and abnormal OHCs with damaged stereocilia or loss of the normal V or W-shaped stereocilia while total absence of stereocilia and rupture of the cuticular plate were considered as absent OHCs.

Statistical Analysis

Statistical analysis was performed after evaluating the conformity of normal distribution. As data

Figure 3. The surface of the organ of Corti in the control group: intact rows of outer hair stereocilia in the basal turn

were not convenient for parametric tests, intra-group comparisons were performed by means of Wilcoxon test, whereas intergroup comparisons were performed with the Mann-Whitney U test. Kruskal-Wallis test was applied for inter-group comparisons for more than two groups.

RESULTS

Electrophysiology

The ABR thresholds for the click stimulus were compared before and after drug administration in all groups (Figure 2). For the click stimulus, there was a significant ABR threshold difference among the experimental groups (Mann-Whitney U test, $p < 0.05$) after drug administration. Group 3 had significantly lower ABR thresholds compared to Group 2 or Group 4 (Kruskal-Wallis test, $p < 0.05$), and Group 2 had significantly higher ABR thresholds compared to Group 1 or Group 3 (Kruskal-Wallis test, $p < 0.05$). There was no significant difference regarding ABR thresholds in the control group before and after drug administration (Wilcoxon test $p > 0.05$).

Analysis of SEM

In the present study, we evaluated OHC degeneration in the surface anatomy of the organ of Corti in experimental and control groups. In Group 1 (control group), no morphology of OHC degeneration

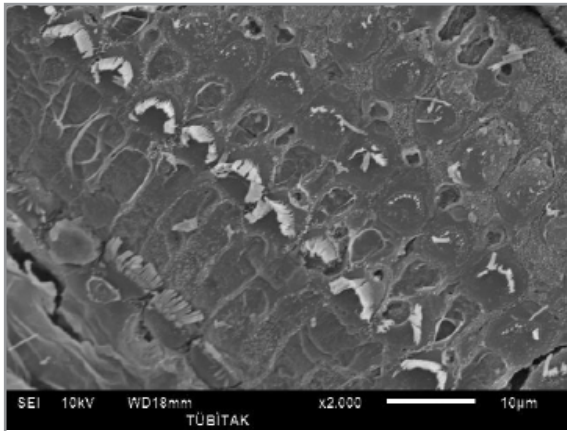

Figure 4. SEM micrograph depicting severe damage of all rows and rupture of cuticular plate of outer hair stereocilia in basal turn of the organ of Corti in the surface topography in the cisplatin group

was noted in the basal, middle and apex regions of cochlea (Figure 3). The SEM findings (Figure 4 and 5) in Group 2 (cisplatin) and Group 4 (cisplatin/physiological saline) revealed severe damage in OHCs at the basal and middle turns of the cochlea compared to Group 1 (control) and Group 3 (cisplatin/steroid) in which the cells exhibited deformed stereocilia or completely ruptured cuticular plates (Figure 4) in OHCs. In Group 3, OHCs with damaged stereocilia were observed only in the basal turns of cochlea (Figure 6). In Group 4, OHCs with severe damage were observed in the basal and middle turns of cochlea (Figure 5). When we compared Group 3 with Group 4 to evaluate the effect of intratympanic steroid administration,

Figure 6. SEM micrograph in the steroid group: less damage in the outer hair stereocilia in the basal turn of the organ of Corti in surface examination

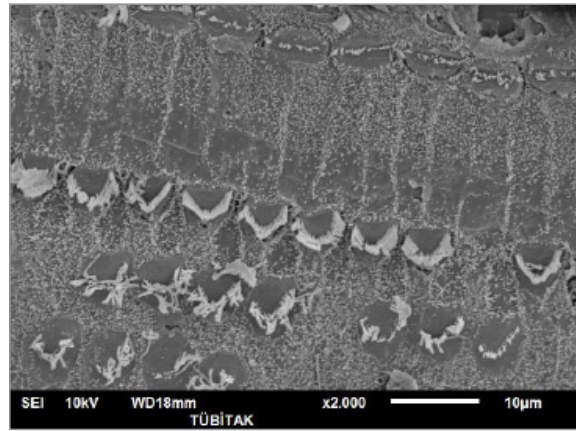

Figure 5. SEM micrograph: topographical examination of the organ of Corti in the physiological saline group reveals severe damage in outer hair stereocilia in the basal turn.

we found that Group 3 had less severely damaged OHCs, whereas Group 4 demonstrated severe loss of OHCs and total absence of stereocilia.

DISCUSSION

The ototoxic effect of cisplatin is characterised by irreversible, progressive, bilateral hearing loss at high frequencies accompanied by tinnitus. Factors that affect the incidence of ototoxicity include route of administration, cumulative dose, age, dietary factors, serum protein levels, genetic factors and history of cranial radiotherapy.^{3,4,7,24} In their analysis, Bokemeyer et al.²⁵ investigated the ototoxicity incidence observed after treatment of testicular cancer with a cumulative cisplatin dose of 400 mg/m², and they diagnosed ototoxicity symptoms in 17 (20%) out of the 86 cases included in their study. Although histopathology of cisplatin-induced ototoxicity is well-defined, the exact mechanism underlying the hearing loss remains unknown. The most striking histological features seen in cochleas of cisplatin-treated animals are the degeneration and loss of sensory cells in the organ of Corti.²⁶ This loss typically starts at the first row of OHCs in the basal turn of cochlea, followed by the other OHC rows.^{21,26,27} With increasing doses or prolonged administration, it progresses towards more apically located cochlear turns and, eventually, to the single row of inner hair cells.²⁶ Studies have shown that cisplatin causes an increase in auditory threshold due to the blockade of ion transduction

channels and degeneration of sensory cells.^{18,28} Reactive oxygen species, which are thought to play a role in cisplatin-induced ototoxicity, are associated with the consumption of antioxidant enzymes.^{18,29} With the consumption of antioxidant enzymes; superoxide, hydrogen peroxide and toxic lipids result in calcium penetration into cochlear cells, triggering apoptosis.²⁸⁻³⁰

Several studies have been performed to prevent cisplatin-induced ototoxicity. In an experimental study where intraperitoneal cisplatin 16 mg/kg was administered to rats, Rybak et al.¹⁸ used diethyldithiocarbamate, 4-methylbenzoic acid, ebselen and lipoic acid as protective agents, and measured auditory brainstem response in each group before and 3 days after the treatment. Based on the cisplatin dose and occurrence of ototoxic effect 26 in previous studies¹⁸⁻²⁰, ABR measurements were performed after Day 3. The group receiving cisplatin was found to have significant ABR threshold shifts while animals receiving protective agents had preserved ABR thresholds. Wang et al.³¹ administered sodium thiosulphate, which has otoprotective effects during cisplatin administration in rats, as intracochlear perfusion at a clinically high therapeutic dose. While no degeneration was observed in outer hair cells in the organ of Corti in ultrastructural analyses or hearing loss in electrophysiological measurements, marked loss of hearing and outer hair cells was seen in the group receiving cisplatin. Nader et al.²⁷ used intratympanic lactate as a protective agent for cisplatin ototoxicity. Intratympanic lactate offers significant partial protection against cisplatin-induced ototoxicity at mid-frequencies. In their study on albino guinea pigs, Yumusakhuylu et al.¹⁹ found a significant shift in ABR threshold resulting from the loss of OHCs in basal, middle and apical turns after the 3rd day of intraperitoneal treatment with cisplatin 10 mg/kg/day (two days-12 h interval dose). In our study, the ABR threshold shift and OHC degeneration in the basal and middle turns of cochlea were observed particularly in the group receiving cisplatin. In an experimental model, Li et al.²⁰ demonstrated that sodium salicylate provides protection against the ototoxic effects of cisplatin without decreasing the anti-tumour potency of cisplatin. In the same study, intraperitoneal sodium salicylate 100 mg/kg/day was used for 5 days, and after the 2nd day,

intraperitoneal cisplatin 16 mg/kg/day was administered to rats for 3 days, and the rats followed with auditory brainstem response were found to be protected from the ototoxic effect.

In experimental studies^{19,21,23}, it was observed that the area damaged in cochlea after cisplatin administration was the organ of Corti accompanied by OHC loss, and even though this damage was more severe in the basal turn, it was observed in all turns of cochlea. Our SEM findings in the cisplatin group showed severe damage in the OHCs at the basal and middle turn of cochlea compared to the control group and the cisplatin/steroid group. In several experimental studies, protective agents against cisplatin ototoxicity have been used through systemic¹⁹ or intratympanic²¹ routes. With the intratympanic method, the protective agent reaches inner ear directly and with a high concentration without affecting other organs, and systemic side effects are quite fewer.³²

The use of intratympanic protective agents to prevent cisplatin-induced ototoxicity has been investigated in animal models, but most studies have focused on intratympanic glucocorticoids.^{11-13,15,21,27} The underlying reason of using corticosteroids may be the reduced inflammation by autoimmune dysfunction through the immune effects, or the direct effects on the inner ear neuroepithelium.¹¹ Proposed mechanisms of action include the notion that steroids move through the round window, improve cellular oedema and metabolic disorders of the inner ear, provide membrane stabilisation and suppress irritative or hypersensitive conditions in sensory cells of the inner ear through sedative effects.^{11,12} In our study, in the groups that received intratympanic steroid injections and physiological saline in addition to the cisplatin dose, the ABR test and electrophysiological measurements to determine the ototoxic effects revealed that the threshold difference was lower in the steroid group compared to the cisplatin group and the cisplatin/physiological saline group, and ultrastructural evaluations showed reduced degeneration in outer hair cells of the organ of Corti. Diffuse perilymph was shown with the topical administration of dexamethasone and methylprednisolone in the round window.³³ Intratympanic administration to the inner ear provides higher steroid concentrations com-

pared to intravenous or oral administration. Methylprednisolone had the highest concentration and was the most permanent agent in endolymph and perilymph among the three drugs analysed.^{11,33,34} In a study by Bird et al. comparing the effectiveness of intratympanic versus systemic steroid injections in patients with cochlear implants, perilymph and plasma methylprednisolone levels were looked at, and while methylprednisolone was 33 times higher in the perilymph of patients who received intratympanic injection, plasma methylprednisolone concentrations were 136 times lower compared to those who received systemic administration.³⁵ This study also supports the transition from experimental studies to clinical trials regarding the potential use of intratympanic steroid administration.

Results of our study have shown that cisplatin causes ototoxic damages which have an apparent degenerative effect, particularly on OHC stereocilia in the cochlea. Hair cell stereocilia are the receptors of cochlea which process and transform the sound in inner ear. Hair cell depolarisation occurs through the stereocilia. Degenerative changes result in an ion blockade by affecting the ion channels on stereocilia. With this ion blockade, there can be no auditory nerve activation to generate the necessary action potential in hair cells. We observed this findings in our electrophysiological study, and we found further ABR threshold shift in the groups receiving cisplatin compared to the steroid group. We observed at the ultrastructural level that when intratympanic steroid was used as a protective agent along with cisplatin, there was less degeneration in hair cell stereocilia morphology, and our electrophysiological study also showed less threshold shift in ABR. In conclusion, we believe that intratympanic steroid administration has a protective effect against ototoxic damage caused by cisplatin treatment. However, our analysis consisted of only three days, and we are not sure whether this protective effect persists longer than three days.

Acknowledgments:

We are grateful to The Scientific and Technological Research Council of Turkey-Marmara Research Centre (TUBITAK-MAM), Gebze, Kocaeli, for their support with the SEM examination.

This study was presented as a oral presentation in the 34. National Congress of Turkish Society for Otorhinolaryngology & Head Neck Surgery, Antalya, Turkey (10-14 November 2012).

REFERENCES

1. Rybak LP. Vestibular and Auditory Ototoxicity. In: Otolaryngology Head & Neck Surgery. Cummings CW, Flint PW, Haugley BH, et al.,(eds). 4th edition PA: Elsevire-Mosby, 2005: 2933-2943.
2. Sedó-Cabezón L, Boadas-Vaello P, Soler-Martín C, Llorens J. Vestibular damage in chronic ototoxicity: a mini-review. *Neurotoxicology* 43: 21-27, 2014.
3. Rybak LP, Kanno H. Ototoxicity. In: Otorhinolaryngology Head and Neck Surgery. Ballenger JJ, Snow JB, (eds). 15th ed. PA, Williams&Wilkins, 1996: 1102-1108.
4. Lebwohl D, Canetta R. Clinical development of platinum complexes in cancer therapy: an historical perspective and an update. *Eur J Cancer* 34: 1522-1534, 1998.
5. Safirstein R, Winston J, Goldstein M, et al. Cisplatin nephrotoxicity. *Am J Kidney Dis* 8: 356-367, 1986.
6. Singh G, Koropatnick J. Differential toxicity of cis and trans isomers of dichlorodiammineplatinum. *J Biochem Toxicol* 3: 223-233, 1988.
7. Rybak LP, Whitworth CA. Ototoxicity: therapeutic opportunities. *Drug Discov Today* 10:1313-1321, 2005.
8. Chirtes F, Albu S. Prevention and restoration of hearing loss associated with the use of cisplatin. *Biomed Res Int* 2014: 925485, 2014.
9. Schimer BP, Parker KL. Adrenocorticotropic hormone adrenocortical steroids and their synthetic analogs; inhibitors of the synthesis and actions of adrenocortical hormones. In: *The pharmacological basis of therapeutics*. Hardman JG, Gilman AG, Limbird LE (eds). 9th edition. New York, McGraw-Hill Companies, 1996: 1459-1485.
10. Chrousos GP, Margioris AN. Adrenocorticosteroids & Adrenocortical antagonists. In: *Basics and Clinical Pharmacology*. Katzung BG (eds). 8th edition. San Francisco, McGraw-Hill companies, 2001: 660-678.
11. Lavigne P, Lavigne F, Saliba I. Intratympanic corticosteroids injections: a systematic review of literature. *Eur Arch Otorhinolaryngol* 273: 2271-2281, 2016.
12. Engmér BC, Videhult PP, Ekborn A, et al. Local treatment of the inner ear: a study of three different polymers aimed for middle ear administration. *Acta Otolaryngol* 135: 985-994, 2015.
13. Meyer T. Intratympanic treatment for tinnitus: A review. *Noise&Health* 15: 83-90, 2013.
14. Nagura M, Iwasaki S, Wu R, et al. Effects of corticosteroid, contrast medium and ATP on focal microcirculatory disorders of the cochlea. *Eur J Pharmacol* 366: 47-53, 1999.

15. Himeno C, Komeda M, Izumikawa M, et al. Intra-cochlear administration of dexamethasone attenuates aminoglycoside ototoxicity in the guinea pig. *Hear Res* 67: 61-70, 2002.
16. Park SK, Choi D, Russell P, et al. Protective effect of corticosteroid against the cytotoxicity of aminoglycoside otic drops on isolated cochlear outer hair cells. *Laryngoscope* 114: 768-771, 2004.
17. Hargunani CA, Kempton JB, DeGagne JM, Trune DR. Intratympanic injection of dexamethasone: time course of inner ear distribution and conversion to its active form. *Otol Neurotol* 27: 564-569, 2006.
18. Rybak LP, Whitworth C, Somani S. Application of antioxidants and other agents to prevent cisplatin ototoxicity. *Laryngoscope* 109: 1740-174, 1999.
19. Yumusakhuyul AC, Yazici M, Sari M, et al. Protective role of resveratrol against cisplatin induced ototoxicity in guinea pigs. *Int J Pediatr Otorhinolaryngol* 76: 404-408, 2012.
20. Li G, Sha SH, Zotova E, et al. Salicylate protects hearing and kidney function from cisplatin toxicity without compromising its oncolytic action. *Lab Invest* 82: 585-596, 2002.
21. ÖZEL HE, Özdoğan F, Gürgeç SG, et al. Comparison of the protective effects of intratympanic dexamethasone and methylprednisolone against cisplatin-induced ototoxicity. *J Laryngol Otol* 130: 225-34, 2016.
22. Poyrazoglu E, Gungor A, Ugur G, et al. Demonstration of the effects of otological ciprofloxacin on cochlea with scanning electron microscopy: (Experimentally study). *KBB ve Bas Boyun Cerrahisi Dergisi* 5: 116-121, 1997. (Article in Turkish with an abstract in English).
23. Salehi P, Akinpelu OV, Weissbluth S, et al. Attenuation of cisplatin ototoxicity by otoprotective effects of nanoencapsulated curcumin and dexamethasone in a guinea pig model. *Otol Neurotol* 35: 1131-9, 2014.
24. Weissbluth S, Peleva E, Daniel SJ. Platinum-induced ototoxicity: a review of prevailing ototoxicity criteria. *Eur Arch Otorhinolaryngol* 274: 1187-1196, 2017.
25. Bokemeyer C, Berger CC, Hartmann JT. Analysis of risk factors for cisplatin induced ototoxicity in patients with testicular cancer. *Br J Cancer* 77: 1355-1362, 1998.
26. Campbell KC, Meech RP, Rybak LP, Hughes LF. D-Methionine protects against cisplatin damage to the stria vascularis. *Hear Res* 138: 13-28, 1999.
27. Nader ME, Theoret Y, Saliba I. The role of intratympanic lactate injection in the prevention of cisplatin-induced ototoxicity. *Laryngoscope* 120: 1208-1213, 2010.
28. Rybak LP, Whitworth CA, Mukherjee D, Ramkumar V. Mechanisms of cisplatin induced ototoxicity and prevention. *Hear Res* 226: 157-167, 2007.
29. Dehne N, Lautermann J, Petrat F, et al. Cisplatin ototoxicity: involvement of iron and enhanced formation of superoxide anion radicals. *Toxicol Appl Pharmacol* 174: 27-34, 2001.
30. Rybak LP, Husain K, Morris C, et al. Effect of protective agents against cisplatin ototoxicity. *Am J Otol* 21: 513-520, 2000.
31. Wang J, Lloyd Faulconbridge RV, Fetoni A, et al. Local application of sodium thiosulfate prevents cisplatin-induced hearing loss in the guinea pig. *Neuropharmacology* 45: 380-393, 2003.
32. Light LP, Silverstein H. Transtympanic perfusion: indications and limitations. *Curr Opin Otolaryngol Head Neck Surg* 11: 334-339, 2003.
33. Yang J, Wu H, Zhang P, et al. The pharmacokinetic profiles of dexamethasone and methylprednisolone concentration in perilymph and plasma following systemic and local administration. *Acta Otolaryngol* 128: 496-504, 2008.
34. Parnes LS, Sun AH, Freeman DJ. Corticosteroid pharmacokinetics in the inner ear fluids: An animal study followed by clinical application. *Laryngoscope* 109 (7 pt 2): 1-17, 1999.
35. Bird PA, Begg EJ, Zhang M, et al. Intratympanic versus intravenous delivery of methylprednisolone to cochlear perilymph. *Otol Neurotol* 28: 1124-1130, 2007.

Correspondence:

Dr. Abdullah TAŞ

Trakya Üniversitesi Tıp Fakültesi
Kulak Burun Bogaz Anabilim Dalı
22030 EDİRNE / TURKIYE

Tel: +90 (284) 235 76 42-1230

Fax: +90 (284) 212 61 07

e-mail: abdullahtas@trakya.edu.tr
erdoğanbulut@trakya.edu.tr